



Dr. William Heintz  
Heintz Orthodontics  
Alton, IL

[www.drheintzorthodontics.com](http://www.drheintzorthodontics.com)

## TREATMENT SUMMARY

<b>PATIENT</b>	11-year-old female
<b>CHIEF CONCERN</b>	"My teeth are crooked and I have buck teeth."
<b>DIAGNOSIS</b>	Right: Class I Left: Class I  Class I dental, Class II skeletal. Deep bite, excessive overjet, and crowding. Impacted maxillary left permanent canine.
<b>LENGTH OF TREATMENT</b>	34 months
<b># OF ALIGNERS USED</b>	Upper: 21 + 21 + 14 Lower: 21 + 21 + 14
<b>ADDITIONAL TREATMENT</b>	Sling elastics connected to a button on the maxillary left permanent canine were used for eight months to bring in UL3. Class II elastics were used for six months. Seating elastics were used for two months to seat buccal segment occlusion.
<b>RETENTION</b>	Upper: Vivera® Lower: Vivera®





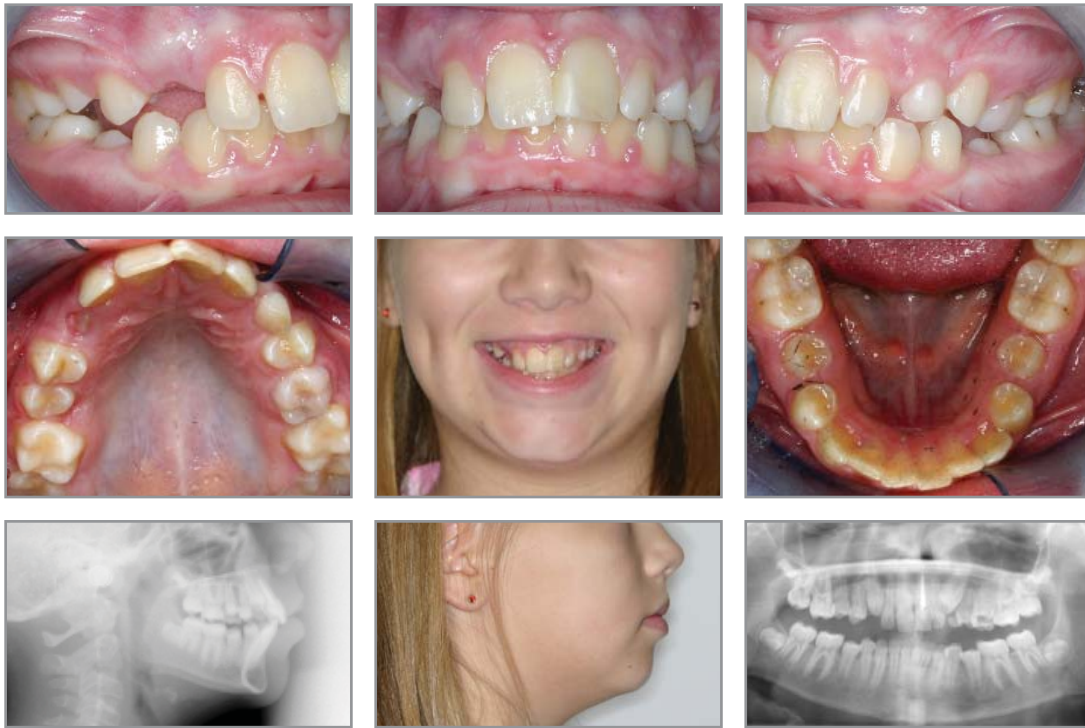

BEFORE



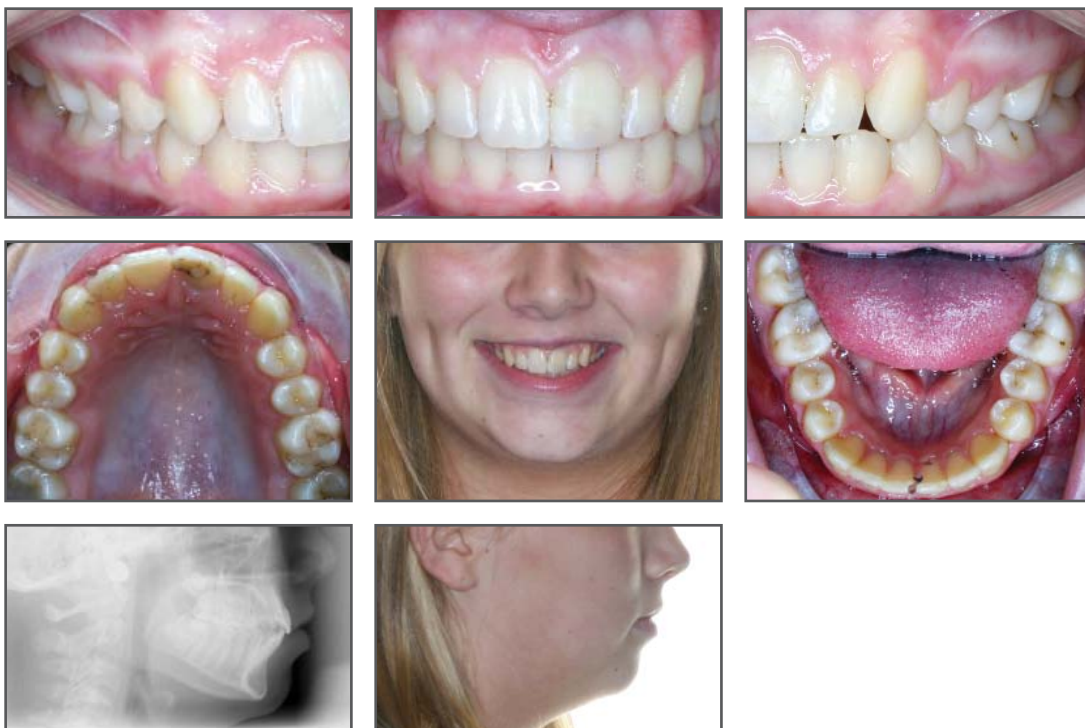

AFTER